

PennHIP Report

Referring Veterinarian: Dr Keith Clement
Email: reception@burnthillsvethosp.com

Clinic Name: Burnt Hills Veterinary Hospital
Clinic Address: 145 Goode Street
Burnt Hills, NY 12027
Phone: (518) 399-5213
Fax: (518) 399-3370

Patient Information

Client: MOORE, GREG
Patient Name: TEDDY
Reg. Name: THEODORE ROOSEVELT OF
WINDY KNOLL GOLDENS
PennHIP Num: 142562
Species: Canine
Date of Birth: 23 Feb 2019
Sex: Male
Date of Study: 28 May 2020
Date of Report: 10 Jun 2020

Tattoo Num:
Patient ID: 32151TEDDY
Registration Num: SS10363308
Microchip Num: 991003911109644
Breed: GOLDEN RETRIEVER
Age: 15 months
Weight: 65.7 lbs/29.8 kgs
Date Submitted: 29 May 2020

Findings

Distraction Index (DI): Left DI = 0.45, the right DI was not computed.

Osteoarthritis (OA): **No radiographic evidence of OA for either hip.**

Cavitation/Other Findings: Cavitation was present on the right hip. Cavitation is harmless to the hip, however it can artificially and temporarily increase the distraction index. Therefore, no laxity score is provided for the right hip.

Interpretation

Distraction Index (DI): One hip cannot be used for the laxity ranking (see Findings). The opposite hip will be used in the analysis. The value of the DI is 0.45.

OA Risk Category: The DI is between 0.31 and 0.49. This patient is at mild risk for hip OA.

Distraction Index Chart:



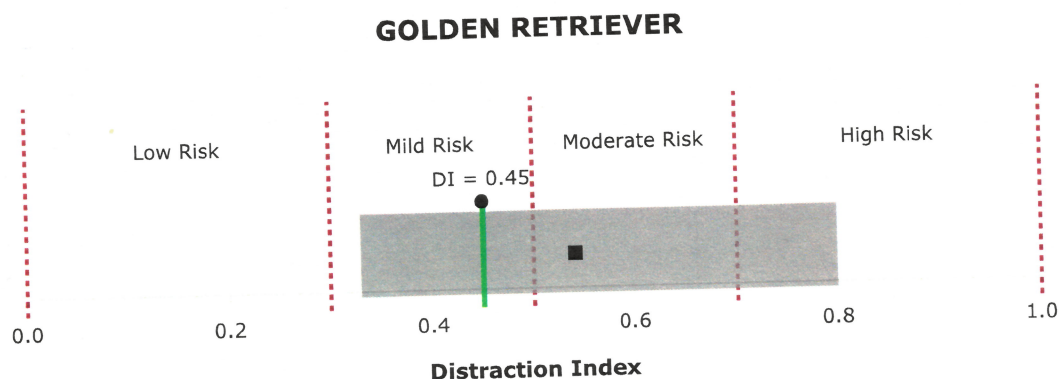

BREED STATISTICS: This interpretation is based on a cross-section of 21137 canine patients of the GOLDEN RETRIEVER breed in the AIS PennHIP database. The gray strip represents the central 90% range of DIs (0.33 - 0.80) for the breed. The breed average DI is 0.54 (solid square). The patient DI is the solid circle (0.45).

SUMMARY: The degree of laxity (DI = 0.45) falls within the central 90% range of DIs for the breed. This amount of hip laxity places the hip at a mild risk to develop hip OA. **No radiographic evidence of OA for either hip.**