

PennHIP Report

Referring Veterinarian: Dr Keith Clement
Email: reception@burnthillsvethosp.com

Clinic Name: Burnt Hills Veterinary Hospital
Clinic Address: 145 Goode Street
Burnt Hills, NY 12027
Phone: (518) 399-5213
Fax: (518) 399-3370

Patient Information

Client: MOORE, Greg
Patient Name: LADY
Reg. Name: Lady Ella Mae Of Windy Knoll Goldens
PennHIP Num: 145881
Species: Canine
Date of Birth: 30 Jan 2020
Sex: Female
Date of Study: 20 Aug 2020
Date of Report: 22 Aug 2020

Tattoo Num:
Patient ID: 32151LADY
Registration Num: SS17667302
Microchip Num:
Breed: GOLDEN RETRIEVER
Age: 7 months
Weight: 51.8 lbs/23.5 kgs
Date Submitted: 21 Aug 2020

Findings

Distraction Index (DI): Right DI = 0.52, Left DI = 0.50.
Osteoarthritis (OA): **No radiographic evidence of OA for either hip.**
Cavitation/Other Findings: No cavitation present.

Interpretation

Distraction Index (DI): The laxity ranking is based on the hip with the greater laxity (larger DI). In this case the DI used is 0.52.

OA Risk Category: The DI is between 0.50 and 0.69. This patient is at moderate risk for hip OA.

Distraction Index Chart:



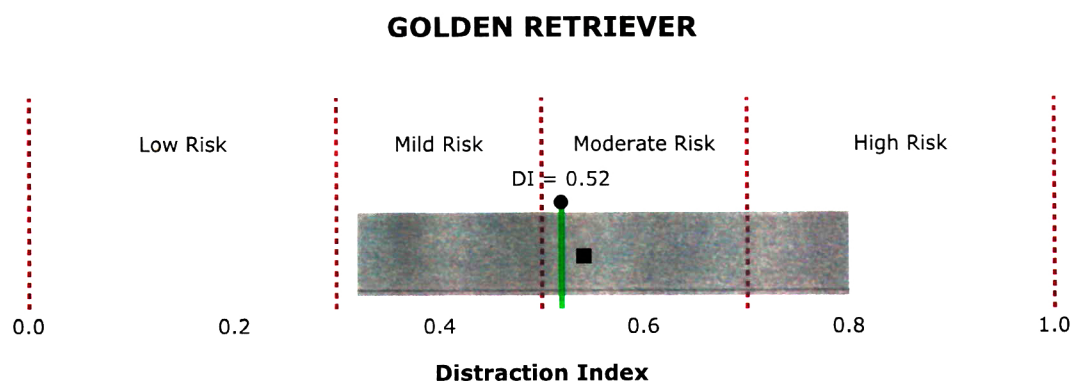

BREED STATISTICS: This interpretation is based on a cross-section of 21419 canine patients of the GOLDEN RETRIEVER breed in the AIS PennHIP database. The gray strip represents the central 90% range of DIs (0.32 - 0.80) for the breed. The breed average DI is 0.54 (solid square). The patient DI is the solid circle (0.52).

SUMMARY: The degree of laxity (DI = 0.52) falls within the central 90% range of DIs for the breed. This amount of hip laxity places the hip at a moderate risk to develop hip OA. **No radiographic evidence of OA for either hip.**